Rev Esp Cardiol. 2011;64(6):515-521

Update: Systemic diseases and the cardiovascular system (V)

Retinal Vascular Signs: A Window to the Heart?

Gerald Liew^a and Jie Jin Wang^{a,b,*}

^a Centre for Vision Research, Department of Ophthalmology and Westmead Millennium Institute, University of Sydney, Sydney, Australia

Article history:
Available online 6 May 2011

Keywords: Coronary heart disease Syndrome X Imaging Microvasculature

Palabras clave: Cardiopatía coronaria Síndrome metabólico Pruebas de imagen Microvasculatura

ABSTRACT

There is increasing recognition that coronary microvascular dysfunction also plays an important role in coronary heart disease. Little is known about this aspect of coronary heart disease due to difficulties in studying the coronary microcirculation directly. The retina is a unique site where the microcirculation can be imaged directly, providing an opportunity to study *in vivo* the structure and pathology of the human circulation and the possibility of detecting changes in microvasculature relating to the development of cardiovascular disease. This review covers the recent progress in research linking retinal vascular signs to coronary heart disease, and finds accumulating evidence that retinal vascular signs may provide a window into the health of the coronary microvasculature. The most widely studied signs, arteriolar narrowing, and more recently, venular dilation, are likely associated with increased risk of coronary heart disease in women, independent of traditional risk factors. Attempts to improve coronary heart disease risk prediction by incorporating retinal vessel caliber size into risk prediction scores complementing traditional algorithms such as the Framingham risk scores have so far been disappointing. Research is ongoing into the predictive utility of other retinal vascular signs. Retinal photography provides long-lasting records that enable monitoring of longitudinal changes in these retinal signs and vascular health.

© 2011 Sociedad Española de Cardiología. Published by Elsevier España, S.L. All rights reserved.

Manifestaciones vasculares retinianas: ¿reflejan el estado del corazón?

RESUMEN

La importancia de la disfunción microvascular en la cardiopatía coronaria está cobrando cada vez más peso. Se sabe poco sobre este aspecto de la cardiopatía coronaria debido a las dificultades para estudiar la microcirculación coronaria directamente. La retina es el único sitio donde se puede obtener imágenes de los capilares directamente, lo que nos da la oportunidad de estudiar in vivo la estructura y la patología de la circulación humana, así como la posibilidad de detectar cambios microvasculares relacionados con el desarrollo de enfermedades cardiovasculares. Esta revisión abarca los últimos avances en investigación, que vinculan las manifestaciones vasculares retinianas con la cardiopatía coronaria, y pone de manifiesto la abundante evidencia científica encontrada de que las manifestaciones vasculares retinianas pueden reflejar el estado de la microvasculatura coronaria. Es probable que las manifestaciones más estudiadas, el estrechamiento de las arteriolas y, más recientemente, la dilatación de las vénulas, estén relacionadas, independientemente de los factores de riesgo tradicionales, con un elevado riesgo de cardiopatía coronaria en las mujeres. Hasta ahora se han visto frustrados los intentos por mejorar la predicción del riesgo de cardiopatía coronaria, que se centraban en la incorporación, como complemento de algoritmos tradicionales como el de Framingham, del caliber de los vasos de la retina a los sistemas de puntuación de predicción del riesgo. Sin embargo, actualmente se están realizando investigaciones sobre el valor predictivo de otras manifestaciones vasculares de la retina. Las fotografías de la retina nos ofrecen registros duraderos que permiten controlar los cambios longitudinales de estas manifestaciones y de la salud

© 2011 Sociedad Española de Cardiología. Publicado por Elsevier España, S.L. Todos los derechos reservados.

INTRODUCTION

Coronary heart disease (CHD) is the leading cause of death worldwide. While the majority of CHD is attributable to coronary artery disease in the epicardial coronary arteries, there is increasing recognition that coronary microvascular dysfunction also plays an important role in CHD.^{1,2} Little is known about this

E-mail address: jiejin_wang@wmi.usyd.edu.au (J.J. Wang).

^b Centre for Eye Research Australia and Department of Ophthalmology, University of Melbourne, Melbourne, Australia

^{*} Corresponding author: Centre for Vision Research, Department of Ophthalmology and Westmead Millennium Institute, University of Sydney C24, Westmead Hospital, NSW 2145, Australia.

Abbreviations

ARIC: Atherosclerosis Risk in Communities study

AVR: arteriole to venule ratio BDES: Beaver Dam Eye Study BMES: Blue Mountains Eye Study

BP: blood pressure

CHD: coronary heart disease RVO: retinal vein occlusion

aspect of CHD due to difficulties in studying the coronary microcirculation directly.

ROLE OF SMALL VESSEL DISEASE IN CORONARY HEART DISEASE

There is a subgroup of patients who present with angina-like chest pains, but when they undergo coronary catheterization and angiography are found to have minimal atherosclerotic plaques, a condition commonly known as cardiac syndrome X. 1,2 It is believed that this group of patients has coronary microvascular dysfunction, based on electrocardiographic evidence of ST-segment depression during spontaneous or stress-induced chest pain, as well as reversible stress-induced defects in myocardial perfusion.³ However, confirming the diagnosis of microvascular dysfunction is difficult due to the lack of noninvasive modalities to image the coronary microcirculation. The microvasculature changes that underlie angina attacks are also unclear, and may be related to focal ischemia in small myocardial regions caused by pre-arteriolar dysfunction.4 This phenomenon of syndrome X appears to occur more commonly in women and in persons with diabetes. Diabetes is known to have profound effects on the microvasculature, supporting a microvascular role in syndrome X.

Analogous evidence supporting a parallel role of microvascular disease in some angina cases comes from the role of microvascular disease in some subtypes of stroke. Lacunar stroke, accounting for a quarter of ischemic stroke cases, ^{5,6} is known from magnetic resonance imaging and autopsy studies to be a disease of small cerebral penetrating arteries, although exact underlying small vessel pathologies are still uncertain. ^{7–9} Recently, there has been renewed interest in studying the microvascular aspects of acute stroke, in an attempt to better understand various causes of acute stroke and thus better target therapies and improve rehabilitation outcomes. It may be that cardiac syndrome X is the cardiac equivalent of lacunar stroke.

RETINAL IMAGING AND RETINAL VASCULAR SIGNS

The retina is a unique site where the microcirculation can be imaged directly, providing an opportunity to study *in vivo* the structure and pathology of the human circulation and the possibility of detecting changes in the microvasculature relating to the development of cardiovascular disease. ^{10–12} Further, the retinal vasculature can be viewed directly not only by ophthalmoscopy but also photography, enabling lasting records over a series of time points. These photographic records can be magnified and studied in detail at a later time. Recent technological advances in high resolution digital photography and image processing software programs ^{13–15} have enabled quantitative and reproducible measurement of various changes in the retinal vasculature, termed retinal vascular signs in this review. Figure 1 shows the application of an image software program to measure retinal arteriolar and venular caliber.

An important observation from initial studies is that various retinal vascular signs, including isolated microaneurysms and hemorrhages, focal arteriolar narrowing, and arterio-venous nicking, are relatively common in the adult population, and are detectable from retinal photographs in 2% to 14% of the nondiabetic population of adults aged over 40 years, ^{16–19} with new signs developing in 6% to 10% of people every 5 years. ^{20–22} Figure 2 provides some examples of these signs, which if severe can be detected on dilated ophthalmoscopy.

Histopathological studies have demonstrated that these retinal signs reflect vascular damage from aging, hypertension, and other processes. 12,23,24 Pathological studies have further suggested that retinal signs are closely related to microvascular pathologies of other organs (eg, in persons with hypertension, the retinal arteriole narrows and its media thickens and develops scleroses). 12 Similar sclerotic changes have been observed in intramyocardial small arterioles, which in the presence of hypertension show luminal narrowing as in the retina.^{25,26} Increased media to lumen ratio of arteries in subcutaneous fat independently predicts risk of cardiovascular disease events including myocardial infarction.^{27,28} Biopsies of these subcutaneous small arteries (usually obtained from gluteal biopsies) indicate that vascular remodeling is one of the first manifestations of target organ damage, occurring before proteinuria or cardiac hypertrophy, and that it is a reversible, dynamic process.^{29,30} Of clinical importance, the magnitude of remodeling of small arteries has prognostic significance over a 10-year period, with worse prognosis for hypertensive subjects with greater magnitude of remodeling.²⁷ Arterioles have a similar structure to small arteries but less elastic and muscular fibers. The retinal vessels offer access to study these small arterial and arteriolar changes noninvasively.

Our group and other investigators have recently applied retinal microvascular imaging to study microvascular pathologies among acute stroke patients. Findings from these studies showed a distinct range of retinal vascular signs more frequently associated with acute lacunar stroke compared to other ischemic stroke subtypes, supporting the view of predominantly localized arteriolar pathologies in the pathogenesis of lacunar stroke, and also suggesting a potential for retinal imaging to be used in studying small vessel disease. 31,32

Analogous to the link between the retina and the brain, there are indications that retinal vascular changes parallel pathological changes in both the coronary micro- and macro-circulation.³³ In a study of 234 participants free from CHD, retinal arteriolar narrowing was strongly associated with reduced myocardial perfusion measures on cardiac magnetic resonance imaging.³³ In other studies, retinopathy lesions were correlated with coronary artery calcification (measured on cardiac computed tomography scanning) in a dose response manner, with more severe lesions associated with worse coronary artery disease on angiography.^{34,35} Thus there are suggestive anatomical, physiological and pathological reasons to believe that changes in the retinal microvasculature may be useful indicators of the vascular structural pathologies of the coronary micro-circulation,³⁶ and that non-invasive retinal assessment may assist CHD risk stratification.³⁶

Different Retinal Vascular Signs Are Associated With Different Coronary Heart Disease Risk Factors

A number of studies have reported that retinal vascular signs are associated with chronic elevation of blood pressure (BP)^{14,37–39} and systemic markers of inflammation and endothelial dysfunction.^{39–42} Studies have demonstrated that narrower retinal arterioles are strongly correlated with elevated ambient BP, and less strongly with prior BP levels.⁴³ A consistent gradient of

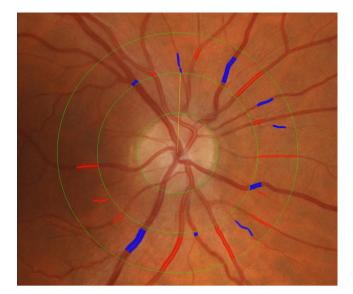

Figure 1. Measurement of retinal arteriolar and venular caliber using an image software program.

association between elevated BP and retinal arteriolar narrowing has also been shown in many studies. 14,37–39 In contrast, wider retinal venules may be a marker for cerebral hypoxia, 44 endothelial dysfunction, hyperglycemia 45 and inflammation. 14,39 Retinopathy lesions, meanwhile, have been associated with hyperglycemia, hypertension, endothelial dysfunction and inflammation. 14,46 Cumulative evidence from these previous studies implies that specific components of retinal vascular signs may convey information on different vascular disease processes and explain why some, but not all, retinal signs are associated with clinical CHD. 47 It may be that retinal vascular signs such as arteriolar

narrowing or venular widening are a summary marker of a patient's lifetime exposure to risk factors, and those with a predominantly hypertensive risk profile tend to have arteriolar narrowing while those with a risk profile of metabolic disorders tend to have venular dilation.

Retinal Vessel Caliber Predicts Risk of Coronary Heart Disease

The Atherosclerosis Risk in Communities (ARIC) study, a US cohort of over 10 000 individuals, was one of the first studies to quantitatively measure arteriolar and venular calibers, and reported that narrower arterioles, represented as lower arteriole to venule ratio (AVR), predicted 3-year risk of CHD events.⁴⁸ This association was found only in women, not in men. 48 Table 1 shows that women with narrower arterioles in the lowest two quintiles had two-fold higher risk of CHD, even after adjusting for traditional risk factors. This study was limited in that it was not clear if arteriolar narrowing or venular widening, or both, were responsible for the association of low AVR with incident CHD. The Blue Mountains Eye Study (BMES, n = 3654) investigators sought to address this question by examining the association of caliber variations of both vessels with CHD mortality. This study reported that wider retinal venules predicted 9-year risk of CHD death in both men and women without a history of pre-existing CHD, while retinal arteriolar narrowing additionally predicted CHD death in women (Table 2).⁴⁹ It should be noted, however, that the Beaver Dam Eye Study (BDES, n = 4926) in the United States did not replicate these associations with 10-year all-cause or cardiovascular mortality. 50 A pooled-data analysis from the BMES and BDES helped address this discrepancy. Retinal photographs in both studies were graded using standardized protocols. Only persons without CHD history were included in the analyses. Over a 10- to 12-year follow up period, both narrower retinal arterioles and wider retinal venules predicted 40% to 70% higher risk of CHD mortality in middle-aged persons (43 to 69 years)⁵¹ (Table 3), with

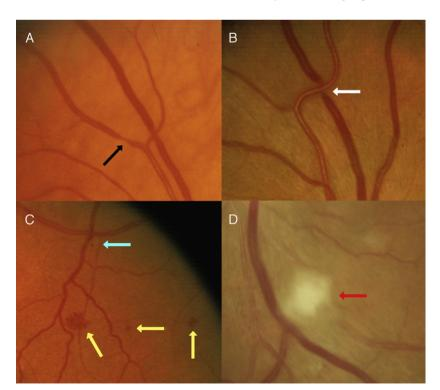

Figure 2. Examples of retinal vascular signs. Black arrow: focal arteriolar narrowing. White arrow: arterio-venous nicking. Yellow arrow: haemorrhage. Blue arrow: microaneurysm. Red arrow: cotton wool spot.

Table 1
Retinal Arteriolar Narrowing and 3-Year Risk of Coronary Heart Disease

Retinal arteriole to venule ratio	Adjusted RR (95% CI) [*]	
	Women	Men
1st quintile (range: 0.57-0.78)	2.2 (1.0-4.6)	1.1 (0.7-1.8)
2nd quintile (range: 0.59-0.82)	2.3 (1.1-4.8)	1.0 (0.6-1.7)
3rd quintile (range: 0.83-0.86)	1.6 (0.8-3.4)	1.2 (0.7-1.9)
4th quintile (range: 0.87-0.91)	1.3 (0.6-2.8)	1.2 (0.7-2.1)
5th quintile (range: 0.91-1.22)	1.0	1.0

RR (95% CI): relative risk and 95% confidence interval (CI).

* Adjusted for age, race, field center, mean blood pressure, diabetes, cigarette smoking, alcohol consumption, waist-hip ratio, sport index, total and HDL cholesterol and triglycerides, and antihypertensive medication use. Source: Wong et al. 48.

weaker associations in those > 70 years. These analyses were limited to CHD mortality outcome rather than CHD events. ⁵¹ A case-control study from the BDES suggested other retinal signs such as retinopathy and focal arteriolar narrowing may also be associated with CHD mortality. ⁵²

The most recent evidence supporting that retinal vessel caliber changes predict CHD comes from a meta analysis of 21 428 individuals, in whom 2076 (9.7%) incident CHD events were recorded.53 These individuals had a mean age of 62 years, all were free of CHD at baseline, and were followed for 5 to 14 years. Analyses adjusted for traditional cardiovascular risk factors. The meta-analysis found that both narrower retinal arterioles and wider retinal venules were associated with an increased risk of CHD in women but not in men. In women, the pooled multivariable-adjusted hazard ratios (HR) were 1.19 (95% confidence intervals [CI] 1.09 to 1.30) per 20 µm decrease in arteriolar caliber and 1.18 (95% CI 1.08 to 1.29) per 20 µm increase in venular caliber. In men, the corresponding results were HRs of 1.05 (95% CI 0.97 to 1.14) per 20 µm decrease in arteriolar caliber and 1.02 (95% CI 0.95 to 1.11) per 20 µm increase in venular caliber. Higher HRs were found amongst women without hypertension or diabetes.⁵³ These results are consistent with the concept that coronary microvascular disease may play a greater role in women than in men,54-56 and may account for sex-based differences in CHD presentation (women with chest pain frequently show nonobstructive coronary angiograms), and in outcomes with revascularization or bypass grafting (worse in women). 26-28,57 Compared to men, women have smaller coronary arteries with more diffuse atherosclerosis and more severely impaired arteriolar vasodilator responses.⁵⁴ Arteriolar narrowing in response to aging, elevated BP and endothelial dysfunction may further compromise myocardial perfusion, leading to increased CHD risk in women. 48,55 The pathophysiological implications of wider retinal venules in predicting increased CHD risk in women is unclear at present

Table 2Nine-Year Risk of Coronary Heart Disease Death in Persons ≤75 Years

No. at risk	RR (95% CI)*
1565	1.9 (1.0-3.5)
1564	2.0 (1.1-3.6)
1210	1.0 (0.7-1.6)
1210	1.8 (1.1-2.7)
	1565 1564 1210

RR (95% CI): relative risk and 95% confidence interval; SD: standard deviation.

Adjusted for age, smoking, diabetes and systolic blood pressure, and arteriolar and venular caliber in the same model.

Source: Wang et al. 49.

but is consistent with reported associations of this retinal vessel change with inflammatory markers, endothelial dysfunction and increased aortic and large arterial wall stiffness.^{58–60}

The finding that retinal vessel caliber independently predicts risk of CHD has led to suggestions that retinal photography and measurement of vessel caliber may help CHD risk stratification. To explore this idea, investigators have analyzed data from the ARIC study to see if incorporating retinal vessel caliber into Framingham risk models improves risk prediction in women. ⁶¹ Area under the receiver operator characteristic curve was used as an indicator of improved prediction, and the investigators found that it increased only from 0.695 to 0.706 (1.7% increase) with the addition of retinal vascular caliber to the Framingham risk model. The conclusion drawn was that the incremental predictive ability of retinal vessels over that of the Framingham model was very modest, and unlikely to influence clinical practice or clinical outcomes meaningfully. ⁶¹

Other Retinal Vascular Signs and Coronary Heart Disease

There is evidence that other retinal vascular signs, in addition to retinal vessel caliber, may also predict CHD, but these other signs have not been investigated in detail. The BDES investigators found that other retinal arteriolar signs such as focal narrowing, arteriovenous nicking, and retinopathy (examples shown in Figure 2) were predictive of higher risk of CHD mortality in the BDES population (Table 3). However, these findings have not been confirmed in other studies.⁵⁰ In persons with diabetes it is well known that retinopathy lesions signal increased cardiovascular risk.⁶²⁻⁶⁵ The ARIC study reported that in persons with type 2 diabetes, the presence of retinopathy lesions was associated with a two-fold higher risk of incident CHD and three-fold higher risk of fatal CHD, independent of glycemia levels, cardiovascular risk factors and large vessel atherosclerosis. 62 The association showed a gradient pattern with increasing retinopathy severity, and was significant in both men (HR 1.89, 95% CI 1.08 to 3.31) and women (HR 2.16, 95% CI 1.16 to 4.02), and in persons without hypertension.⁶² The BMES reported that retinopathy lesions were associated with CHD mortality both in persons with and without diabetes. 66 Further, the additional increased CHD risk associated with retinopathy in persons without diabetes was similar in magnitude to the risk associated with the presence of diabetes alone. ⁶⁶ Similar findings were reported from the Hoorn Study⁶⁷, which was the only other study examining the association of retinopathy with CHD in persons without diabetes.

Retinal vein occlusion (RVO) is an uncommon condition, but due to its association with cardiovascular risk factors, particularly hypertension, it may be an independent predictor of CHD. This question has been addressed by a pooled study of the BMES and BDES. 68 This pooled analysis studied 8384 baseline participants, of whom 96 (1.14%) had RVO at baseline (BDES, n = 38; BMES, n = 58). After follow-up of 12 years, 1312 (15.7%) died of cardiovascularrelated conditions. After adjusting for age, sex, body mass index, hypertension, diabetes, smoking, glaucoma, and study site, RVO was not associated with cardiovascular-related mortality (HR 1.2, 95% CI 0.8 to 1.8) among participants of all ages. However, in persons aged less than 70 years, baseline RVO was associated with higher cardiovascular mortality (HR 2.5, 95% CI 1.2 to 5.2). 68 This result should be balanced with findings from a case control study that recruited 329 patients with RVO and compared their mortality with that of the general population, and found no difference in all cause mortality rates.⁶⁹

Retinal emboli often originate from a cardiac or carotid artery plaque, and whether they predict incident CHD mortality has been studied in the BDES. 70 This study found that the 10-year

Table 3
Retinal Vascular Signs and 10- to 12-Year Coronary Heart Disease Mortality

Retinal vascular sign	Study	Follow-up period (years)	Coronary Heart Disease Mortality Adjusted RR (95% CI) *
Arteriolar narrowing	Pooled BMES, BDES ⁵¹ (cohort studies)	10-12	1.70 (1.27-2.28)
Venular dilation	Pooled BMES, BDES ⁵¹ (cohort studies)	10-12	1.41 (1.06-1.89)
Retinopathy	BDES ⁵² (case-control)	10	1.8 (1.2-2.7)
Focal narrowing	BDES ⁵² (case-control)	10	2.7 (1.0-7.4)
Arterio-venous nicking	BDES ⁵² (case-control)	10	1.8 (0.8-4.5)

BDES, Beaver Dam Eye Study; BMES, Blue Mountains Eye Study; RR (95% CI), relative risk and 95% confidence interval.

* Adjusted for age, sex, smoking, hypertension, diabetes, HDL-C and other risk factors. Arteriolar narrowing defined as measurements within the narrowest quintile; venular dilation as measurements within the widest quintile, with other quintiles as the reference group.

cumulative incidence of retinal emboli was 1.5%, and that retinal emboli were strongly associated with a history of coronary artery bypass surgery (odds ratio [OR] 7.17, 95% CI 3.18 to 16.18).⁷⁰ However, retinal emboli at baseline did not predict CHD mortality over a 10-year period. Results from the BDES were pooled with BMES results, and the combined analysis again found no association between retinal emboli, detected at baseline, and CHD mortality (HR 1.2, 95% CI 0.8 to 1.7), although a strong association with stroke mortality was evident (HR 2.0, 95% CI 1.1 to 3.8).⁷¹ One group examined whether coronary catheterization causes retinal embolisation in 97 patients attending for coronary catheterization. 72 Before catheterization, retinal emboli were observed in 5 patients (5.2%) and no new emboli were found within the 16-hour (median: with a range of 4 to 45 h) postcoronary catheterization period. The presence of angiographic coronary artery disease was not significantly associated with preexisting retinal emboli, and the authors reported no evidence suggesting that coronary catheterization contributes to retinal embolism in the short term. Nonetheless, another similar study found a 2% risk of acute retinal embolism within 3 h post cardiac catheterization.⁷³

CARDIOVASCULAR MEDICATIONS AND THE EYE

Some cardiovascular medications such as amiodarone are known to have ocular side effects. Corneal verticillata, or vortex keratopathy presenting as superficial corneal whorls, is almost universal. These changes are reversible and usually of no clinical consequence. Other side effects include anterior subcapsular lens opacities and optic neuropathy. Amiodarone-induced optic neuropathy is uncommon and not believed to be dose-related. Some patients present with reduction in vision which may be bilateral, most commonly within 12 months of commencing therapy. Visual field defects are often present, as is bilateral optic disc swelling. Symptoms and signs may or may not be reversible on cessation of therapy. Patients on amiodarone who report visual disturbances, particularly within the first year of starting treatment should be referred for ophthalmological review.

Some ocular medications may have cardiovascular effects, such as timolol 0.5%, which is widely used in the treatment of glaucoma. Systemic absorption of topical timolol occurs and is known to result in reduction of heart rate, although without any changes in BP.⁷⁵ This is believed to be due to compensatory increases in peripheral resistance. A report from the BMES found an increased risk of cardiovascular mortality in those taking timolol eye drops, although this may be related to confounding effects from other cardiovascular risk factors.^{76,77} Reduction of systemic absorption can be achieved through instructing patients to apply firm pressure to the lacrimal puncta for a few minutes after instilling the eye drops.

LIMITATIONS OF DATA AND FURTHER RESEARCH

Much of the evidence reported above comes from large, well designed population-based studies with good measures on retinal signs and CHD outcomes. However, it is important to note that the majority of studies have reported only associations with CHD outcomes without direct angiographic evidence of coronary artery disease or coronary microvascular dysfunction. It therefore remains somewhat speculative if retinal microvascular changes do indeed mirror similar coronary microvascular changes. It is also not clear if these changes occur concurrently in multiple end organs or only in one target organ, such as the cerebral or coronary microvasculature, where changes are more correlated to retinal microvasculature than other end organs. Finally, no prospective studies to date have yet examined if retinal microvascular signs predict CHD recurrent events or mortality in persons with pre-existing CHD, a group in whom the risk of CHD is greatest.

CLINICAL IMPLICATIONS

This review finds accumulating evidence that retinal vascular signs may provide a window into the health of the coronary microvasculature. The most widely studied signs, arteriolar narrowing and more recently venular dilation, are likely associated with increased risk of CHD in women, independent of traditional risk factors. Attempts to improve CHD risk prediction via incorporating retinal vessel measurements into risk prediction scores complementing traditional algorithms such as the Framingham risk scores have so far been disappointing. Research is ongoing into the predictive utility of other retinal signs. Another speculative potential application of retinal imaging may be used as a novel method to improve identification and diagnosis precision of cardiac syndrome X. There is a lack of studies examining this potential usage and this field warrants further investigation.

How should current information and retinal imaging be translated into clinical usage? A recent review has recommended an updated classification system of these retinal signs, which, because of their close association with hypertension, are often referred to as hypertensive retinopathy.⁷⁸ This new classification system divides hypertensive retinopathy into 4 levels: none; mild, which refers to the presence of generalized and focal arteriolar narrowing, and arteriovenous nipping; moderate, which refers to the presence of lesions such as microaneurysms and hemorrhages, hard and soft exudates (cotton wool spots) (Fig. 2); and severe, referring to optic disc edema. The authors recommend physicians undertake more vigilant monitoring of cardiovascular risk profiles in patients with mild retinopathy and adopt a more aggressive approach to risk reduction in patients with moderate retinopathy, while optic disc swelling requires urgent intervention to lower BP. The presence of these signs could be elicited either through ophthalmoscopy or photography after pupil dilatation. Patients of ophthalmologists and optometrists often have such photographs taken digitally, which are better records than ophthalmoscopic examination and enable monitoring of longitudinal changes in these retinal signs as well as in vascular health.

FUNDING

Supported by the Australian National Health & Medical Research Council (NHMRC), Canberra, Australia (Project Grants IDs 153948 and 302068, and NHMRC Senior Research Fellowship to J. J. Wang).

CONFLICTS OF INTEREST

None declared.

REFERENCES

- Camici PG, Crea F. Coronary microvascular dysfunction. N Engl J Med. 2007;356:830–40.
- Lo EH, Dalkara T, Moskowitz MA. Mechanisms, challenges and opportunities in stroke. Nat Rev Neurosci. 2003;4:399–415.
- 3. Cannon III RO, Camici PG, Epstein SE. Pathophysiological dilemma of syndrome X. Circulation. 1992;85:883–92.
- 4. Maseri A, Crea F, Kaski JC, Crake T. Mechanisms of angina pectoris in syndrome X. J Am Coll Cardiol. 1991;17:499–506.
- Van der Worp HB, Van Gijn J. Clinical practice. Acute ischemic stroke. N Engl J Med. 2007;357:572–9.
- Bamford J, Sandercock P, Dennis M, Burn J, Warlow C. Classification and natural history of clinically identifiable subtypes of cerebral infarction. Lancet. 1991;337:1521–6.
- 7. Lammie GA. Pathology of small vessel stroke. Br Med Bull. 2000;56:296-306.
- 8. Lammie GA, Brannan F, Slattery J, Warlow C. Nonhypertensive cerebral smallvessel disease. An autopsy study. Stroke. 1997;28:2222–9.
- 9. Fisher CM. Lacunes: small, deep cerebral infarcts. Neurology. 1965;15:774–84.
- Wong TY, McIntosh R. Systemic associations of retinal microvascular signs: a review of recent population-based studies. Ophthalmic Physiol Opt. 2005;25:195–204.
- Wong TY, McIntosh R. Hypertensive retinopathy signs as risk indicators of cardiovascular morbidity and mortality. Br Med Bull. 2005;73-74:57-70.
- Tso MO, Jampol LM. Pathophysiology of hypertensive retinopathy. Ophthalmology. 1982;89:1132–45.
- Wong TY, Knudtson MD, Klein R, Klein BE, Meuer SM, Hubbard LD. Computerassisted measurement of retinal vessel diameters in the Beaver Dam Eye Study: methodology, correlation between eyes, and effect of refractive errors. Ophthalmology. 2004;111:1183–90.
- 14. Wong TY, Mitchell P. The eye in hypertension. Lancet. 2007;369:425–35.
- 15. Wong TY, Mitchell P. Hypertensive retinopathy. N Engl J Med. 2004;351: 2310-7.
- 16. Klein R. Retinopathy in a population-based study. Trans Am Ophthalmol Soc. 1992;90:561–94.
- Klein R, Klein BE, Moss SE, Wang Q. Blood pressure, hypertension and retinopathy in a population. Trans Am Ophthalmol Soc. 1993;91:207–22.
- 18. Klein R, Klein BE, Moss SE, Wang Q. Hypertension and retinopathy, arteriolar narrowing, and arteriovenous nicking in a population. Arch Ophthalmol. 1994;112:92–8.
- 19. Wang JJ, Mitchell P, Leung H, Rochtchina E, Wong TY, Klein R. Hypertensive retinal vessel wall signs in a general older population: the Blue Mountains Eye Study. Hypertension. 2003;42:534–41.
- Klein R, Klein BE, Moss SE. The relation of systemic hypertension to changes in the retinal vasculature: the Beaver Dam Eye Study. Trans Am Ophthalmol Soc. 1997:95:329–48
- 21. Klein R, Myers CE, Lee KE, Klein BE. 15-year cumulative incidence and associated risk factors for retinopathy in nondiabetic persons. Arch Ophthalmol. 2010:128:1568–75
- Cugati S, Cikamatana L, Wang JJ, Kifley A, Liew G, Mitchell P. Five-year incidence and progression of vascular retinopathy in persons without diabetes: the Blue Mountains Eye Study. Eye. 2005;20:1239–45.
- 23. Ashton N, Peltier S, Garner A. Experimental hypertensive retinopathy in the monkey. Trans Ophthalmol Soc UK. 1969;88:167–86.
- Garner A, Ashton N, Tripathi R, Kohner EM, Bulpitt CJ, Dollery CT. Pathogenesis of hypertensive retinopathy. An experimental study in the monkey. Br J Ophthalmol. 1975;59:3–44.
- 25. Tanaka M, Fujiwara H, Onodera T, Wu DJ, Matsuda M, Hamashima Y, et al. Quantitative analysis of narrowings of intramyocardial small arteries in normal hearts, hypertensive hearts, and hearts with hypertrophic cardiomyopathy. Circulation. 1987;75:1130–9.

- Mosseri M, Yarom R, Gotsman MS, Hasin Y. Histologic evidence for small-vessel coronary artery disease in patients with angina pectoris and patent large coronary arteries. Circulation. 1986;74:964–72.
- 27. Rizzoni D, Porteri E, Boari GE, De Ciuceis C, Sleiman I, Muiesan ML, et al. Prognostic significance of small-artery structure in hypertension. Circulation. 2003;108:2230–5.
- De Ciuceis C, Porteri E, Rizzoni D, Rizzardi N, Paiardi S, Boari GE, et al. Structural alterations of subcutaneous small-resistance arteries may predict major cardiovascular events in patients with hypertension. Am J Hypertens. 2007; 20:846–52.
- 29. Schiffrin EL, Park JB, Intengan HD, Touyz RM. Correction of arterial structure and endothelial dysfunction in human essential hypertension by the angiotensin receptor antagonist losartan. Circulation. 2000;101:1653–9.
- 30. Park JB, Schiffrin EL. Small artery remodeling is the most prevalent (earliest?) form of target organ damage in mild essential hypertension. J Hypertens. 2001;19:921–30.
- 31. Lindley RI, Wang JJ, Wong MC, Mitchell P, Liew G, Hand P, et al. Retinal microvasculature in acute lacunar stroke: a cross-sectional study. Lancet Neurol. 2009;8:628–34.
- 32. Doubal FN, Macgillivray TJ, Hokke PE, Dhillon B, Dennis MS, Wardlaw JM. Differences in retinal vessels support a distinct vasculopathy causing lacunar stroke. Neurology. 2009;72:1773–8.
- 33. Wang L, Wong TY, Sharrett AR, Klein R, Folsom AR, Jerosch-Herold M. Relationship between retinal arteriolar narrowing and myocardial perfusion: multiethnic study of atherosclerosis. Hypertension. 2008;51:119–26.
- 34. Wong TY, Cheung N, Islam FM, Klein R, Criqui MH, Cotch MF, et al. Relation of retinopathy to coronary artery calcification: the multi-ethnic study of atherosclerosis. Am J Epidemiol. 2008;167:51–8.
- 35. Tedeschi-Reiner E, Strozzi M, Skoric B, Reiner Z. Relation of atherosclerotic changes in retinal arteries to the extent of coronary artery disease. Am J Cardiol. 2005;96:1107–9.
- Touyz RM. Vascular remodeling, retinal arteries, and hypertension. Hypertension. 2007;50:603–4.
- 37. Sharrett AR, Hubbard LD, Cooper LS, Sorlie PD, Brothers RJ, Nieto FJ, et al. Retinal arteriolar diameters and elevated blood pressure: the Atherosclerosis Risk in Communities Study. Am J Epidemiol. 1999;150:263–70.
- 38. Leung H, Wang JJ, Rochtchina E, Wong TY, Klein R, Mitchell P. Impact of current and past blood pressure on retinal arteriolar diameter in an older population. J Hypertens. 2004;22:1543–9.
- Wong TY, Islam FM, Klein R, Klein BE, Cotch MF, Castro C, et al. Retinal vascular caliber, cardiovascular risk factors, and inflammation: the multiethnic study of atherosclerosis (MESA). Invest Ophthalmol Vis Sci. 2006;47: 2341–50.
- 40. Klein R, Klein BE, Knudtson MD, Wong TY, Tsai MY. Are inflammatory factors related to retinal vessel caliber? The Beaver Dam Eye Study. Arch Ophthalmol. 2006;124:87–94.
- 41. Klein R, Sharrett AR, Klein BE, Chambless LE, Cooper LS, Hubbard LD, et al. Are retinal arteriolar abnormalities related to atherosclerosis?: The Atherosclerosis Risk in Communities Study. Arterioscler Thromb Vasc Biol. 2000; 20:1644–50
- 42. Ikram MK, De Jong FJ, Vingerling JR, Witteman JC, Hofman A, Breteler MM, et al. Are retinal arteriolar or venular diameters associated with markers for cardiovascular disorders? The Rotterdam Study. Invest Ophthalmol Vis Sci. 2004;45:2129–34.
- 43. Wong TY, Hubbard LD, Klein R, Marino EK, Kronmal R, Sharrett AR, et al. Retinal microvascular abnormalities and blood pressure in older people: the Cardiovascular Health Study. Br J Ophthalmol. 2002;86:1007–13.
- 44. De Jong FJ, Vernooij MW, Ikram MK, Ikram MA, Hofman A, Krestin GP, et al. Arteriolar oxygen saturation, cerebral blood flow, and retinal vessel diameters. The Rotterdam Study. Ophthalmology. 2007;115:887–92.
- 45. Ikram MK, Janssen JA, Roos AM, Rietveld I, Witteman JC, Breteler MM, et al. Retinal vessel diameters and risk of impaired fasting glucose or diabetes: the Rotterdam study. Diabetes. 2006;55:506–10.
- Nguyen TT, Wong TY. Retinal vascular manifestations of metabolic disorders. Trends Endocrinol Metab. 2006;17:262–8.
- 47. Wong TY. Is retinal photography useful in the measurement of stroke risk? Lancet Neurol. 2004;3:179–83.
- Wong TY, Klein R, Sharrett AR, Duncan BB, Couper DJ, Tielsch JM, et al. Retinal arteriolar narrowing and risk of coronary heart disease in men and women. The Atherosclerosis Risk in Communities Study. JAMA. 2002;287: 1153-9.
- Wang JJ, Liew G, Wong TY, Smith W, Klein R, Leeder S, et al. Retinal vascular caliber and the risk of coronary heart disease-related mortality. Heart. 2006:92:1583-7.
- Wong TY, Knudtson MD, Klein R, Klein BE, Hubbard LD. A prospective cohort study of retinal arteriolar narrowing and mortality. Am J Epidemiol. 2004:159:819–25.
- 51. Wang JJ, Liew G, Klein R, Rochtchina E, Knudtson MD, Klein BE, et al. Retinal vessel diameter and cardiovascular mortality: pooled data analysis from two older populations. Eur Heart J. 2007;28:1984–92.
- 52. Wong TY, Klein R, Nieto FJ, Klein BE, Sharrett AR, Meuer SM, et al. Retinal microvascular abnormalities and 10-year cardiovascular mortality: a population-based case-control study. Ophthalmology. 2003;110:933–40.
- McGeechan K, Liew G, Macaskill P, Irwig L, Klein R, Klein BE, et al. Metaanalysis: retinal vessel caliber and risk for coronary heart disease. Ann Intern Med. 2009;151:404–13.

- 54. Pepine CJ, Kerensky RA, Lambert CR, Smith KM, Von Mering GO, Sopko G, et al. Some thoughts on the vasculopathy of women with ischemic heart disease. J Am Coll Cardiol. 2006;47 Suppl 3:S30–5.
- Bugiardini R, Bairey Merz CN. Angina with "normal" coronary arteries: a changing philosophy. JAMA. 2005;293:477–84.
- Buchthal SD, Den Hollander JA, Merz CN, Rogers WJ, Pepine CJ, Reichek N, et al. Abnormal myocardial phosphorus-31 nuclear magnetic resonance spectroscopy in women with chest pain but normal coronary angiograms. N Engl J Med. 2000;342:829–35.
- 57. Bairey Merz CN, Shaw LJ, Reis SE, Bittner V, Kelsey SF, Olson M, et al. Insights from the NHLBI-Sponsored Women's Ischemia Syndrome Evaluation (WISE) Study: Part II: gender differences in presentation, diagnosis, and outcome with regard to gender-based pathophysiology of atherosclerosis and macrovascular and microvascular coronary disease. J Am Coll Cardiol. 2006;47 Suppl 3:S21-9.
- Liew G, Wang JJ, Mitchell P, Wong TY. Retinal vascular imaging: a new tool in microvascular disease research. Circ Cardiovasc Imaging. 2008;1:156–61.
- Cheung N, Sharrett AR, Klein R, Criqui MH, Islam FM, Macura KJ, et al. Aortic distensibility and retinal arteriolar narrowing: the multi-ethnic study of atherosclerosis. Hypertension. 2007;50:617–22.
- 60. Cheung N, Islam FM, Jacobs Jr DR, Sharrett AR, Klein R, Polak JF, et al. Arterial compliance and retinal vascular caliber in cerebrovascular disease. Ann Neurol. 2007:62:618–24
- McGeechan K, Liew G, Macaskill P, Irwig L, Klein R, Sharrett AR, et al. Risk prediction of coronary heart disease based on retinal vascular caliber (from the Atherosclerosis Risk In Communities [ARIC] Study). Am J Cardiol. 2008;102: 58–63
- 62. Cheung N, Wang JJ, Klein R, Couper DJ, Richey Sharrett AR, Wong TY. Diabetic retinopathy and the risk of coronary heart disease: the Atherosclerosis Risk in Communities Study. Diabetes Care. 2007;30:1742–6.
- 63. Miettinen H, Haffner SM, Lehto S, Ronnemaa T, Pyorala K, Laakso M. Retinopathy predicts coronary heart disease events in NIDDM patients. Diabetes Care. 1996:19:1445–8.
- 64. Targher G, Bertolini L, Tessari R, Zenari L, Arcaro G. Retinopathy predicts future cardiovascular events among type 2 diabetic patients: The Valpolicella Heart Diabetes Study. Diabetes Care. 2006;29:1178.
- 65. Turner RC, Millns H, Neil HA, Stratton IM, Manley SE, Matthews DR, et al. Risk factors for coronary artery disease in non-insulin dependent diabetes mellitus:

- United Kingdom Prospective Diabetes Study (UKPDS: 23). BMJ. 1998;316: 823-8.
- Liew G, Wong TY, Mitchell P, Cheung N, Wang JJ. Retinopathy predicts coronary heart disease mortality. Heart. 2009;95:391–4.
- 67. Van Hecke MV, Dekker JM, Nijpels G, Moll AC, Van Leiden HA, Heine RJ, et al. Retinopathy is associated with cardiovascular and all-cause mortality in both diabetic and nondiabetic subjects: the hoorn study. Diabetes Care. 2003; 26:2958.
- 68. Cugati S, Wang JJ, Knudtson MD, Rochtchina E, Klein R, Klein BE, et al. Retinal vein occlusion and vascular mortality: pooled data analysis of 2 population-based cohorts. Ophthalmology. 2007;114:520–4.
- 69. Christoffersen N, Gade E, Knudsen L, Juel K, Larsen M. Mortality in patients with branch retinal vein occlusion. Ophthalmology. 2007;114:1186–9.
- Klein R, Klein BE, Moss SE, Meuer SM. Retinal emboli and cardiovascular disease: the Beaver Dam Eye Study. Trans Am Ophthalmol Soc. 2003; 101:173–80.
- 71. Wang JJ, Cugati S, Knudtson MD, Rochtchina E, Klein R, Klein BE, et al. Retinal arteriolar emboli and long-term mortality: pooled data analysis from two older populations. Stroke. 2006;37:1833–6.
- Thyer I, Kovoor P, Wang JJ, Taylor B, Kifley A, Lindley R, et al. Coronary catheterisation does not lead to retinal artery emboli in short-term followup of cardiac patients. Stroke. 2007;38:2370–2.
- 73. Kreis AJ, Nguyen T, Rogers S, Wang JJ, Harper CA, Clark DJ, et al. Acute retinal arteriolar emboli after cardiac catheterization. Stroke. 2008;39:3086–7.
- Kanski JJ. Drug-induced disorders. Clinical ophthalmology, 6th ed., London: Elsevier; 2007.
- Nieminen T, Lehtimaki T, Maenpaa J, Ropo A, Uusitalo H, Kahonen M. Ophthalmic timolol: plasma concentration and systemic cardiopulmonary effects. Scand J Clin Lab Invest. 2007;67:237–45.
- Lee AJ, Wang JJ, Kifley A, Mitchell P. Open-angle glaucoma and cardiovascular mortality: the Blue Mountains Eye Study. Ophthalmology. 2006;113: 1069-76.
- 77. Lama PJ. Topical beta-adrenergic blockers and glaucoma: a heart-stopping association? Ophthalmology. 2006;113:1067–8.
- Lloyd CE, Klein R, Maser RE, Kuller LH, Becker DJ, Orchard TJ. The progression of retinopathy over 2 years: the Pittsburgh Epidemiology of Diabetes Complications (EDC) Study. J Diabetes Complications. 1995;9:140–8.